Clinical Feasibility Study of Combined Opto-Acoustic and Ultrasonic Imaging Modality Providing Coregistered Functional and Anatomical Maps of Breast Tumors

Jason Zalev¹, Don Herzog¹, Bryan Clingman¹, Tom Miller¹, Sergey Ermilov², Vyacheslav Nadvoretsky², Andre Conjusteau², Richard Su², Dmitri Tsyboulski², Alexander Oraevsky², Pamela Otto³, Kenneth Kist³, N. Carol Dornbluth³, B. Michelle McCorvey³

¹Seno Medical Instruments, San Antonio, Texas, USA ²TomoWave Laboratories, Houston, Texas, USA ³University of Texas Health Science Center, San Antonio, Texas, USA







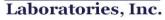



Ultrasound Breast Lesions

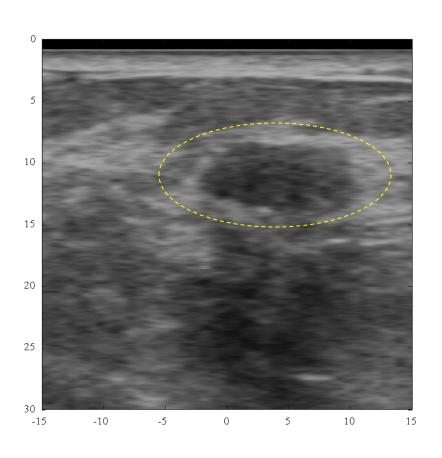

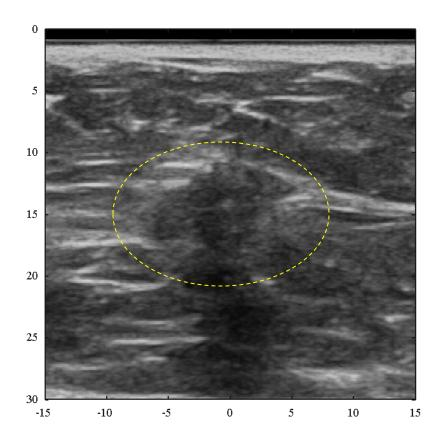



Clinical Breast Imaging

- MRI, X-ray, PET, Ultrasound
- Not specific or sensitive enough
- Need imaging modality that can help reduce unnecessary biopsy and improve early detection



The Imagio™ System — The Combination of OA and US —

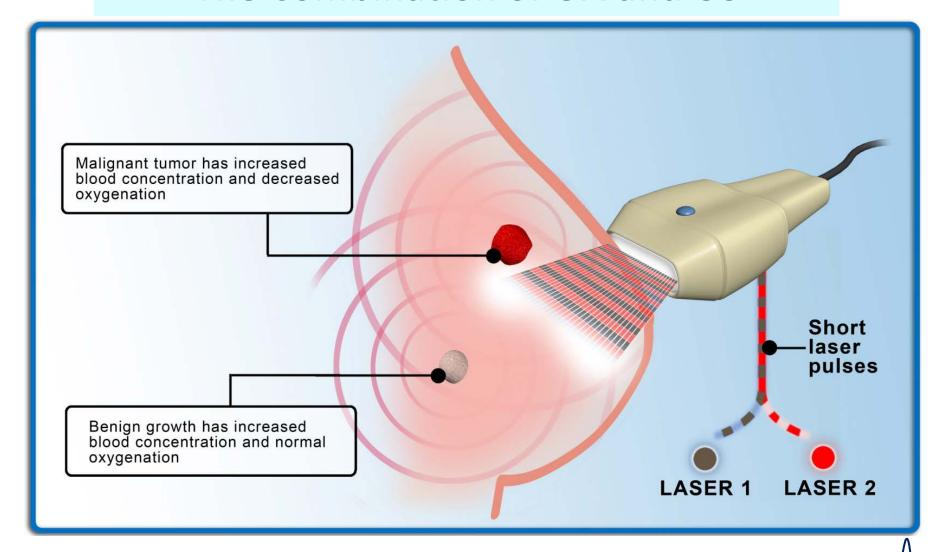



Image Contrast and Resolution versus Depth

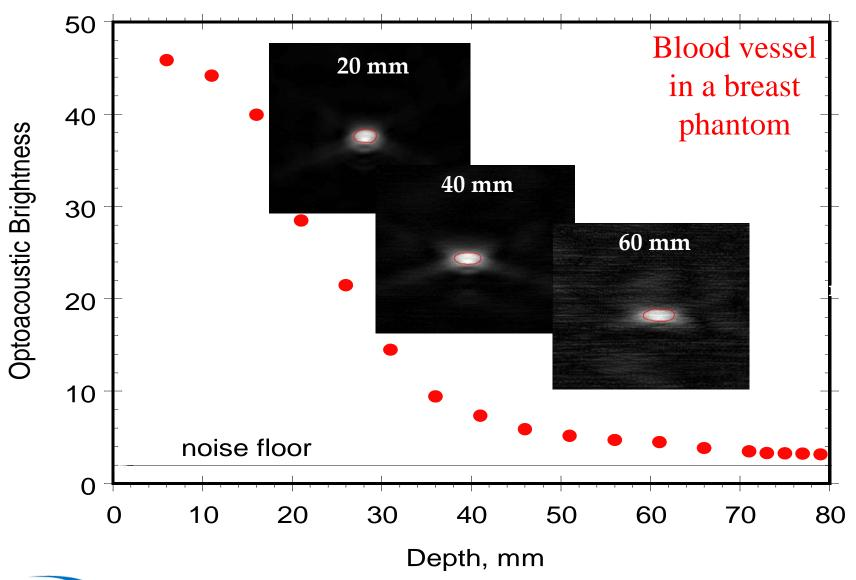



Fluence of Blood Vessel in Tissue

Blood Vessel Diameter: 5mm

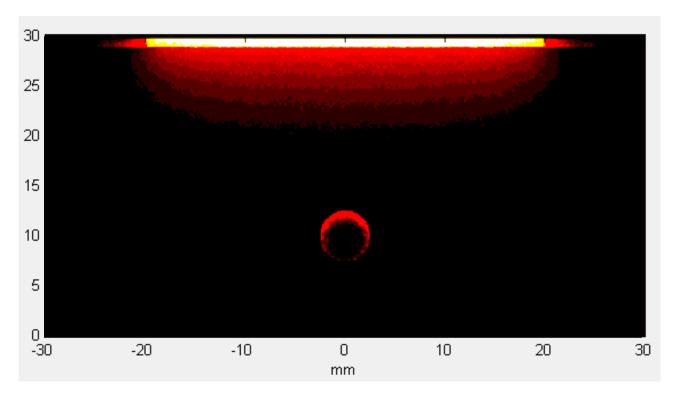



Real-time Optoacoustic vs Ultrasound Imaging of Blood Vessels

Ulnar Artery and a vein in Human

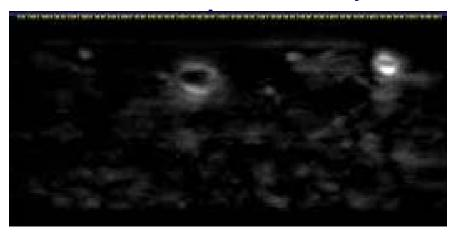

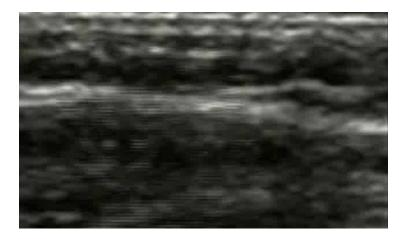

Opto-acoustic image provides high contrast of blood

Ultrasonic Image provides high contrast of tissue morphology



Optical Absorption of Tissue as a Function of Laser Wavelength

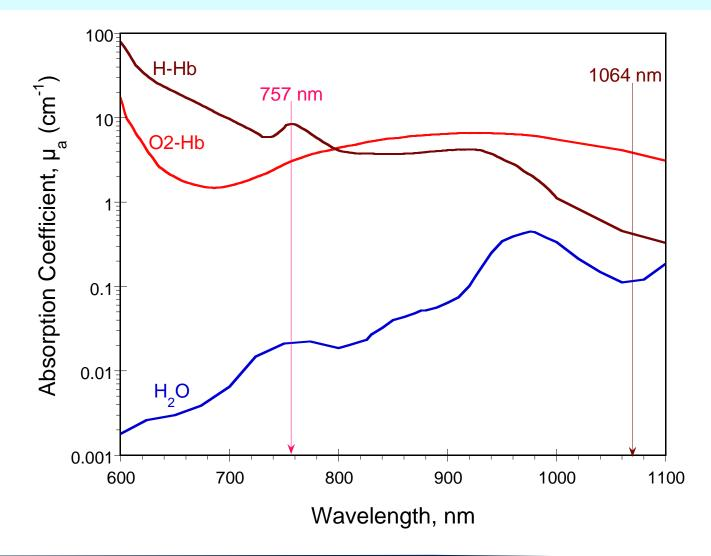



Imaging Calibration Phantom

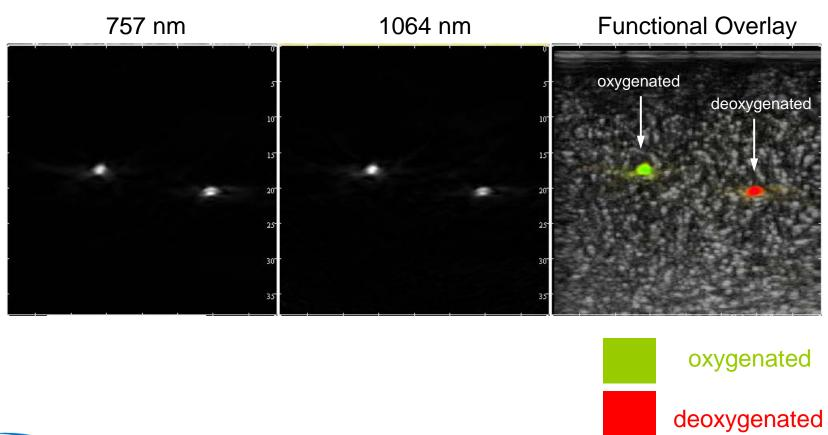



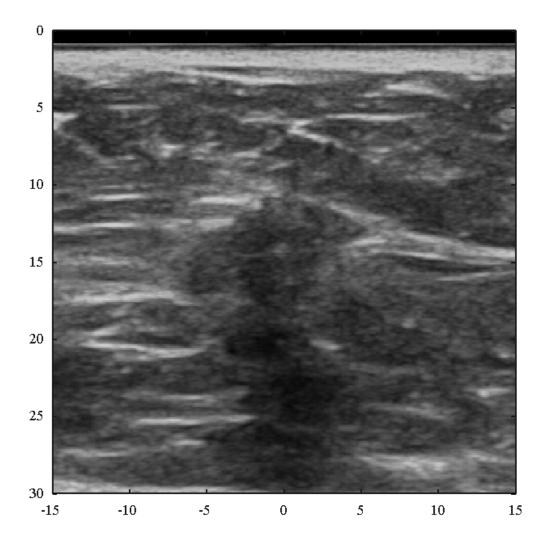



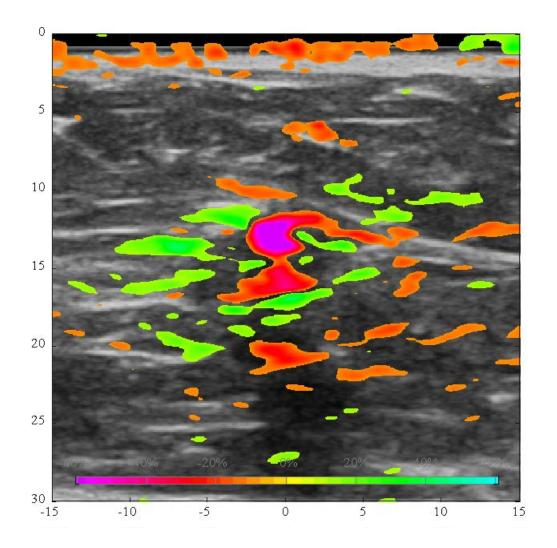



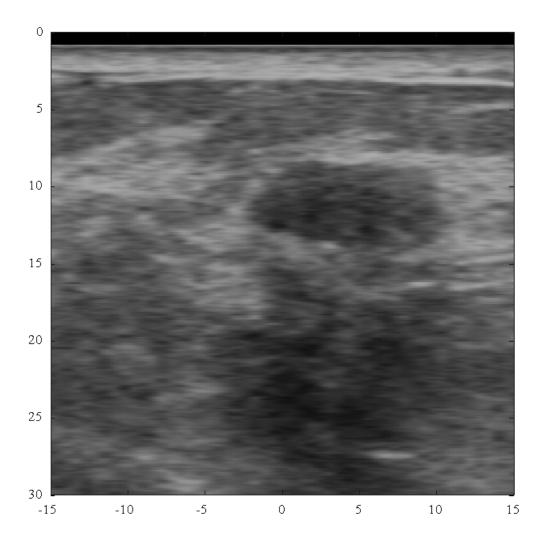



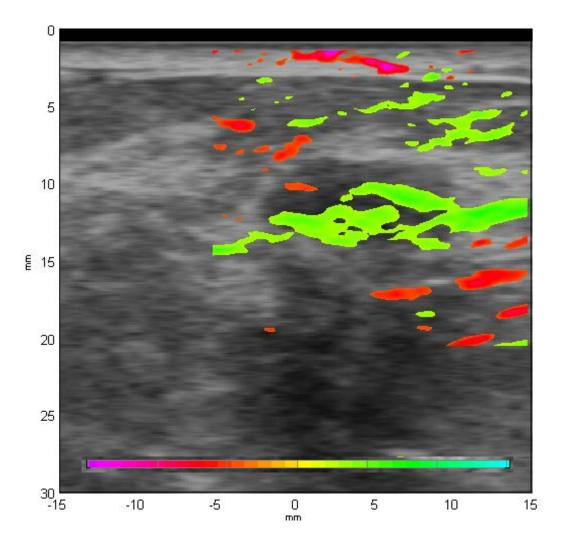



Invasive Ductal Carcinoma

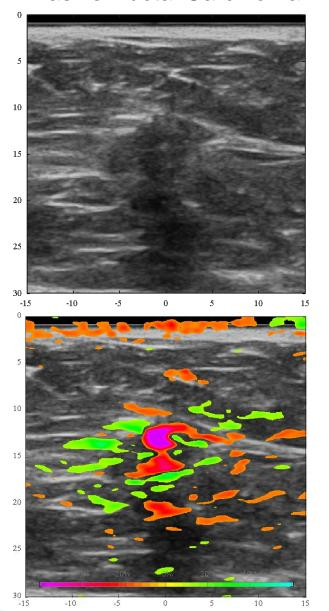

Fibroadenoma

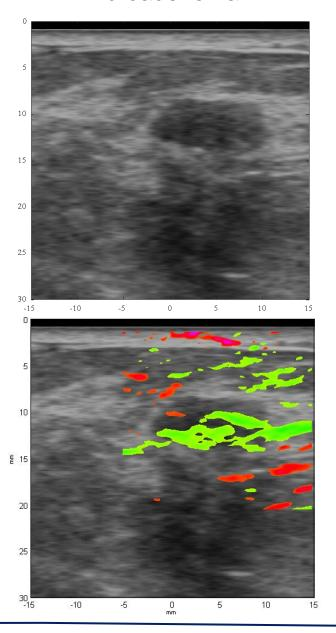



Summary

- Other types of optical imaging provides high contrast BUT low resolution in deep tissue
- Ultrasound provides high resolution and tissue morphology, BUT low contrast for blood
- Optoacoustic imaging provides high contrast with molecular specificity, quantitative information and high resolution in the depth of tissue



Questions?

